GAMBAR ANATOMI SISTEM PERNAFASAN



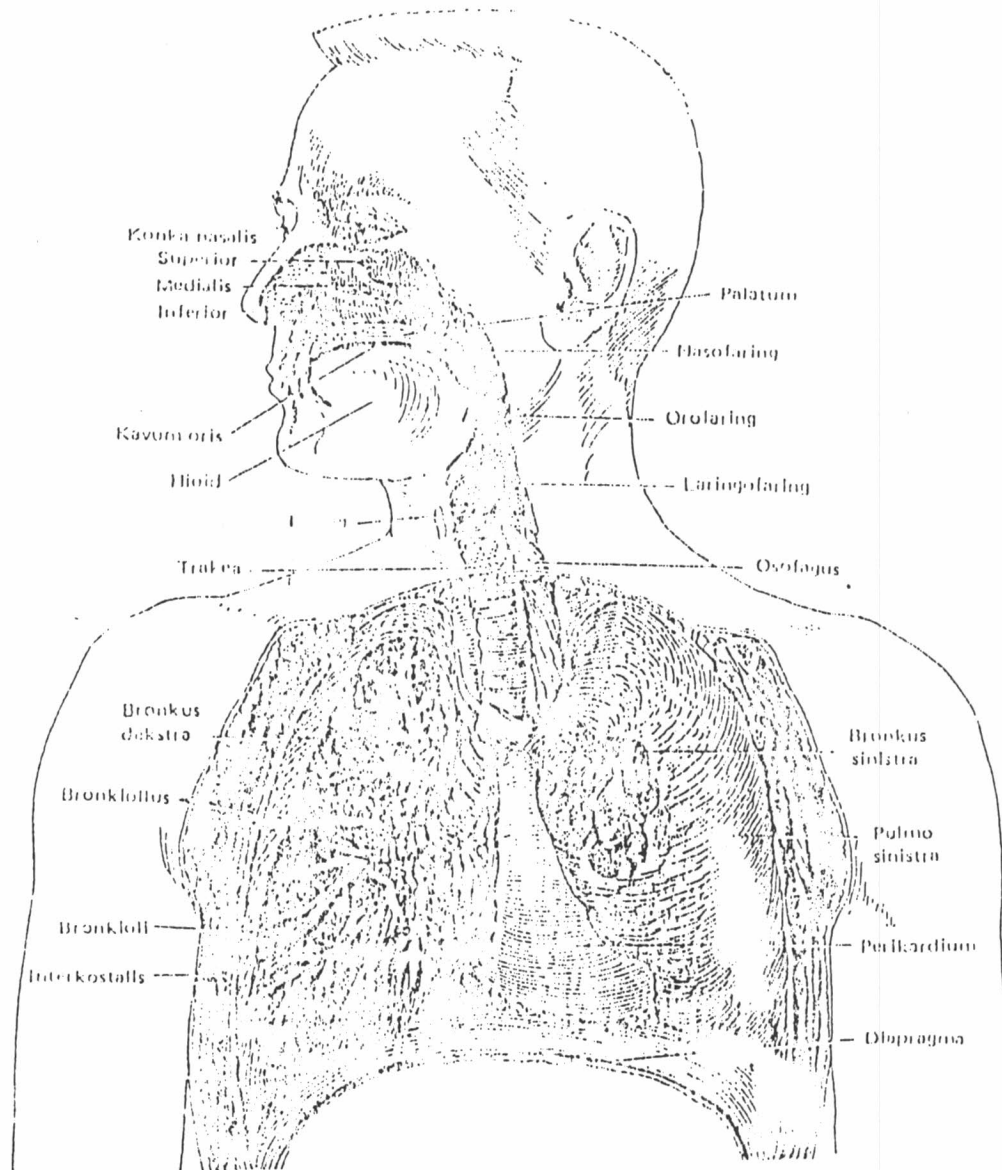

Dikutip dari : Anatomi Fisiologi , EGC, Jakarta : 106

GAMBAR PENAMPANG PLEURA



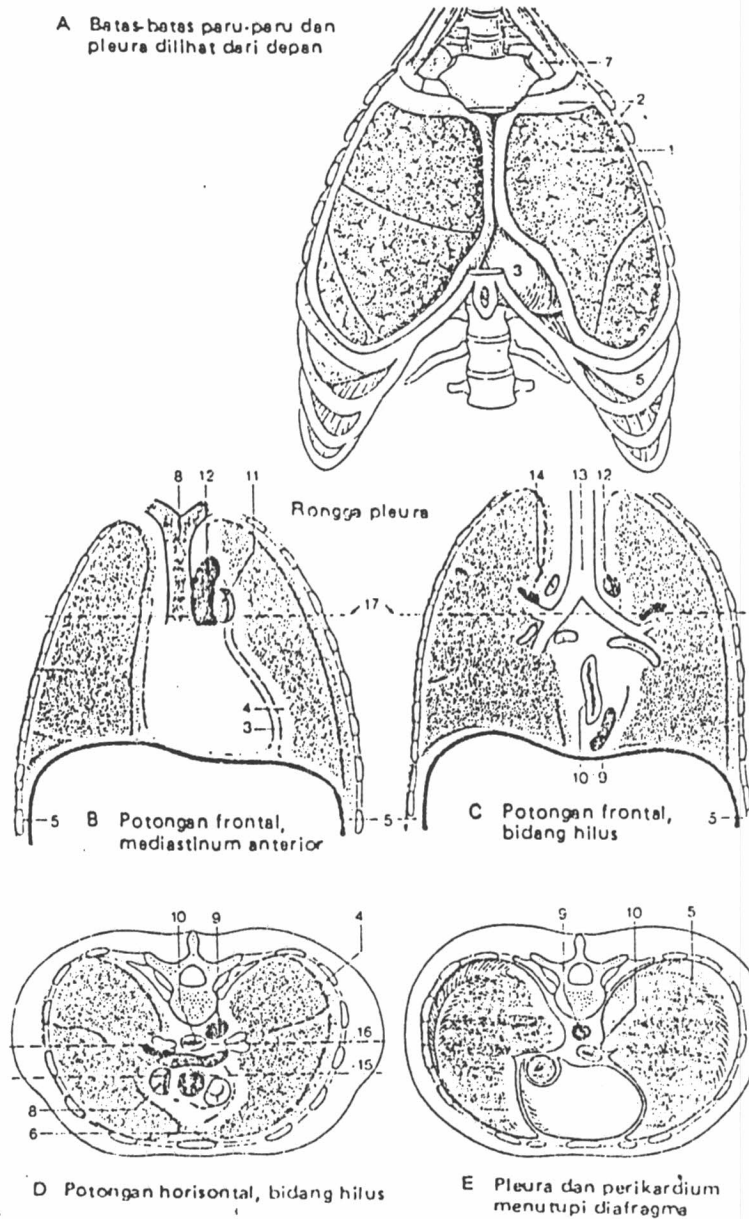

Keterangan Gambar :

- | | | |
|-------------------------------------|----------------------------|---------------------------------------|
| 1. Pleura Viseralis. | 6. Recessus Mediastinalis. | 11. Ruang Pericardium dan Peritonium. |
| 2. Pleura Parietalis. | 7. Kubah pleura. | 12. Recessus Costodiaphragmaticus. |
| 3. Pericardium. | 8. Pleura Viseralis. | 13. Recessus Mediastinalis. |
| 4. Ruang Pericardiu dan Peritonium. | 9. Pleura Parietalis. | 14. Kubah pleura. |
| 5. Recessus Costodiaphragmaticus. | 10. Pericardium. | |

Dikutip dari : Color Atlas and Textbook of Human Anatomi, Warner Kale, 1990